Friday, January 6, 12

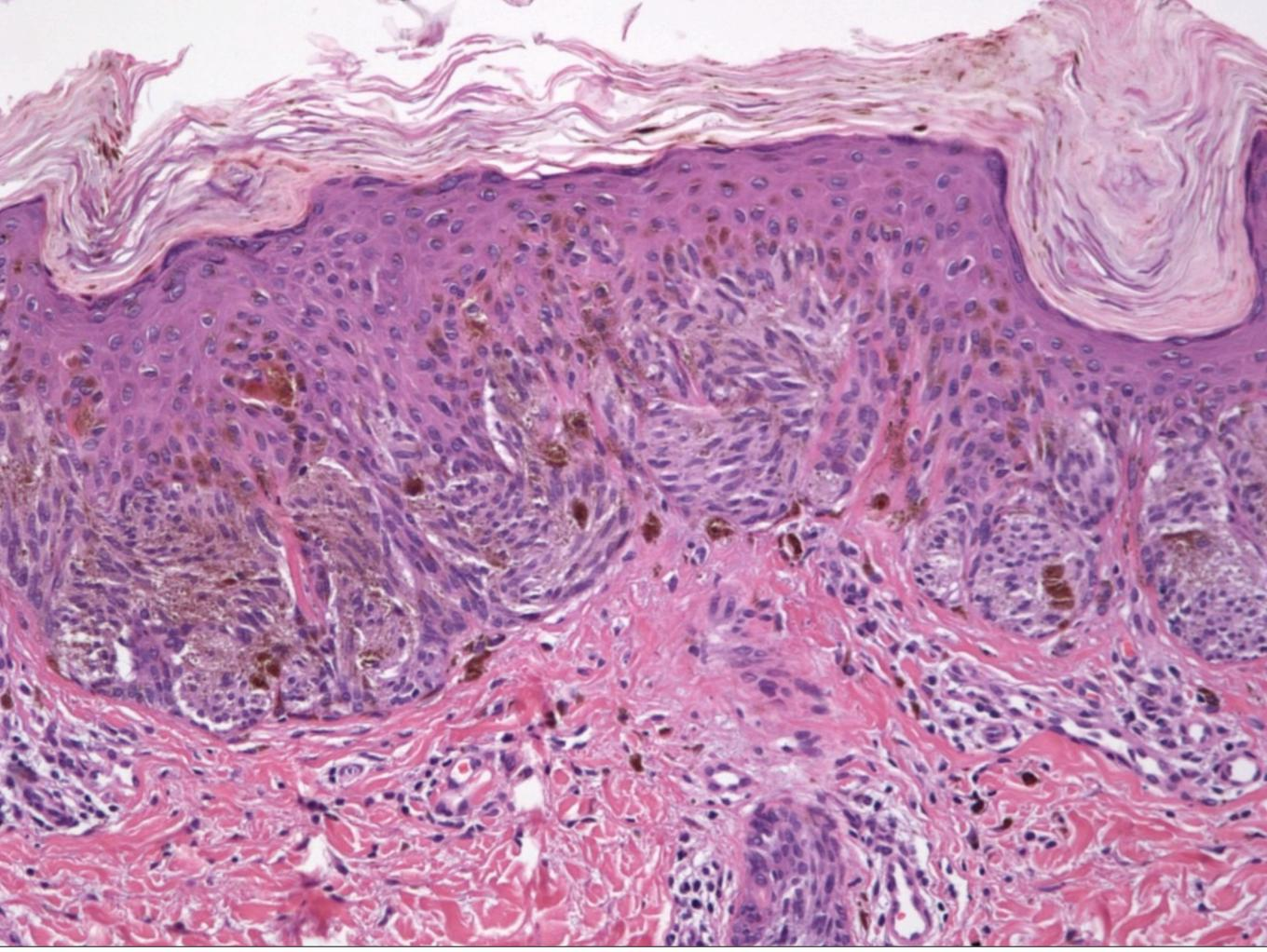

Friday, January 6, 12



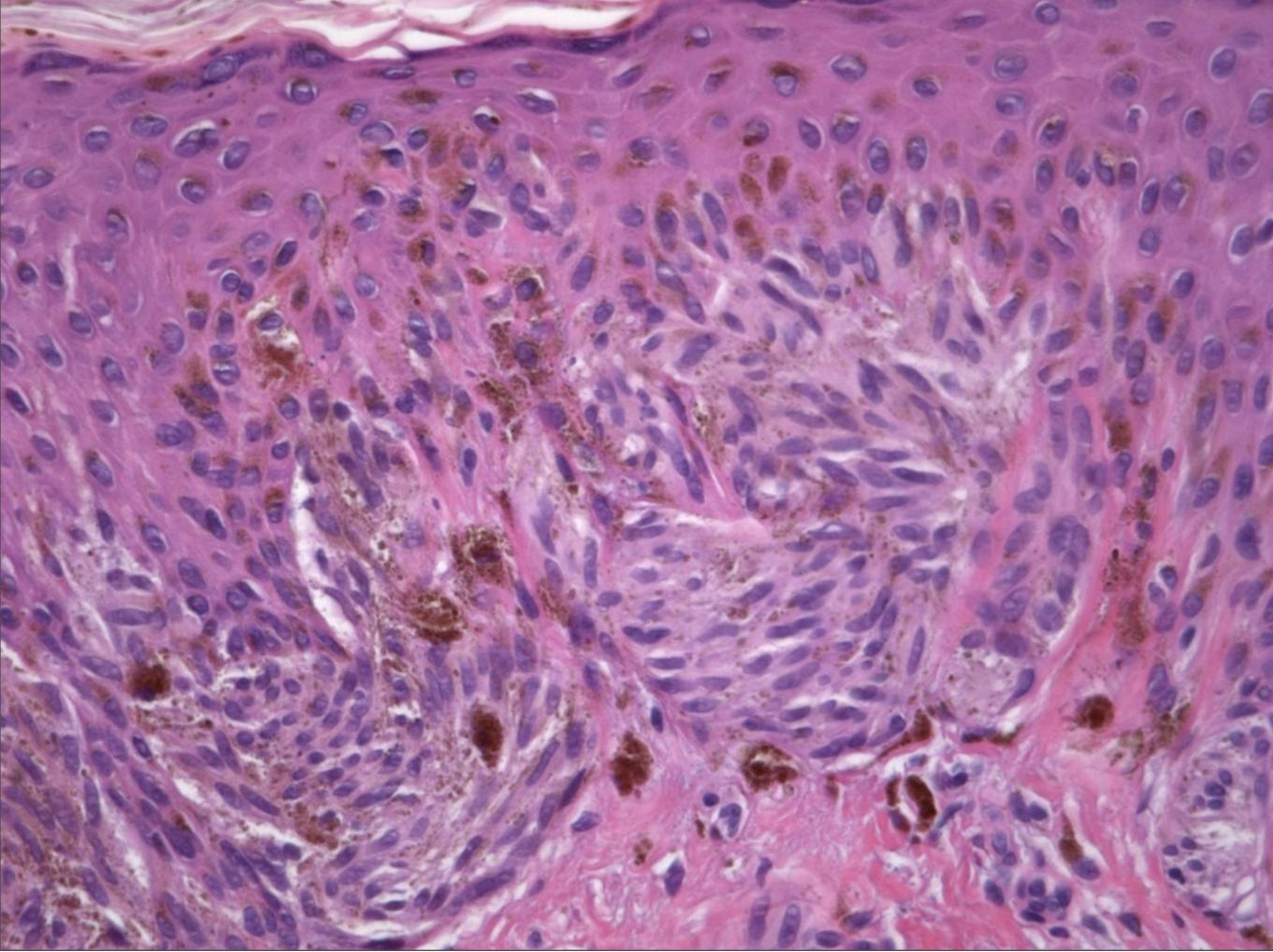

Friday, January 6, 12

Pigmented Spindle Cell Nevus of Reed



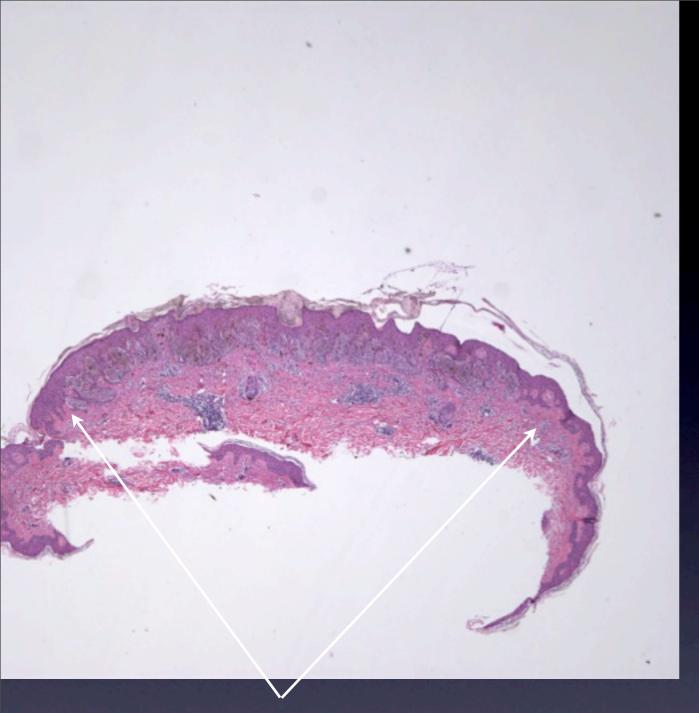

Symmetric and sharply circumscribed at periphery

Pigmented spindled melanocytes